

Broomfield VascLab		
Hosp Number	Consultant YOW	Date exam 18-04-2019

LOWER LIMB COLOUR DUPLEX VENOUS ASSESSMENT

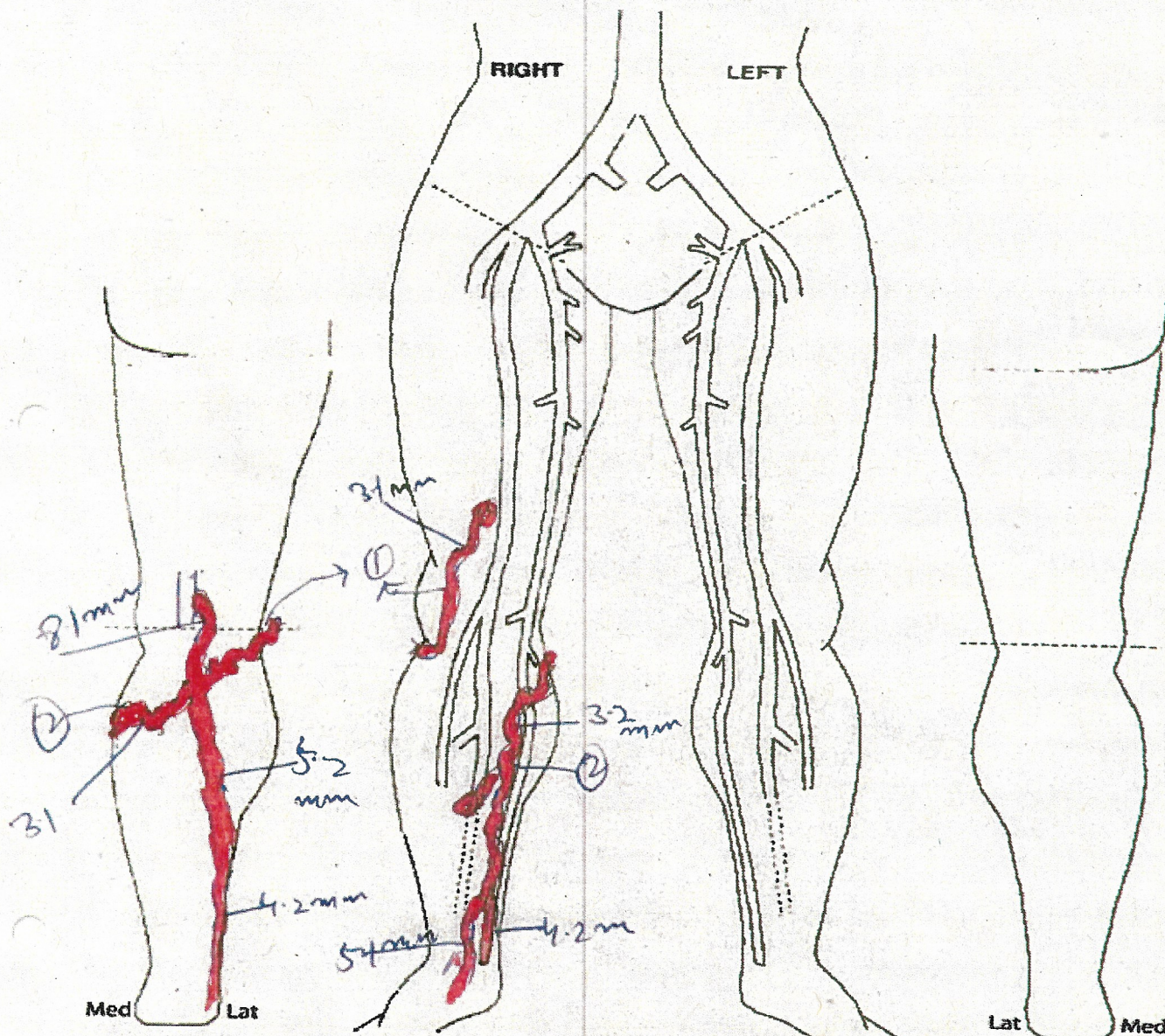

Right Leg;

LSV and deep veins patent and competent.
 SPJ and SSV incompetent diameter 4.2mm to 8.1mm . Joined by tortuous vein from lateral knee and gives rise to a varicose vein after origin which descends anteriorly and downward to the foot ,anterior to medial malleolus.

Scan performed and reported by: Ikhtlaq Rana